50 MHZ ULTRASOUND IMAGE OF FEMALE TEAR TROUGH



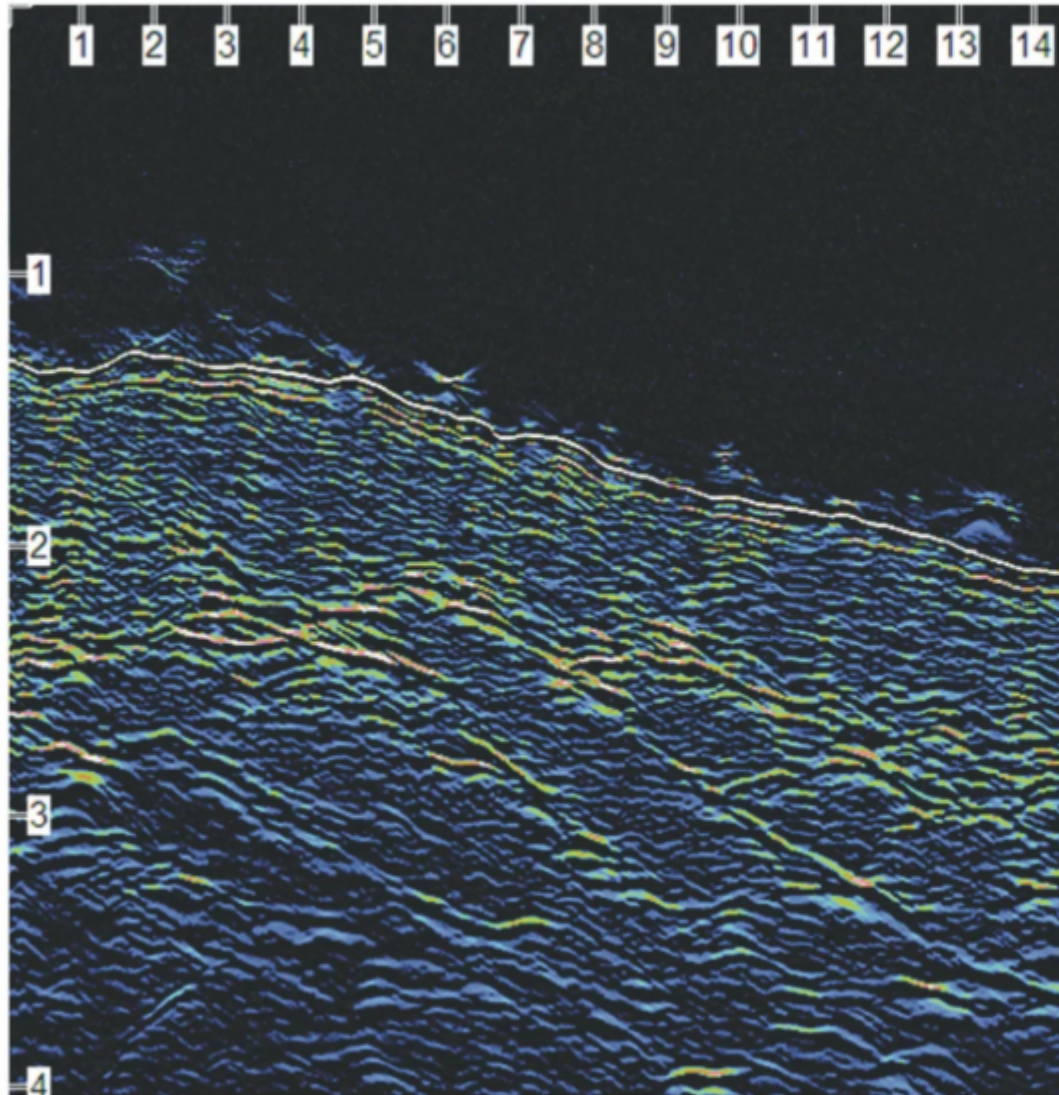

PRE JUVASONIC
TEAR TROUGH
62 YEAR OLD WOMAN



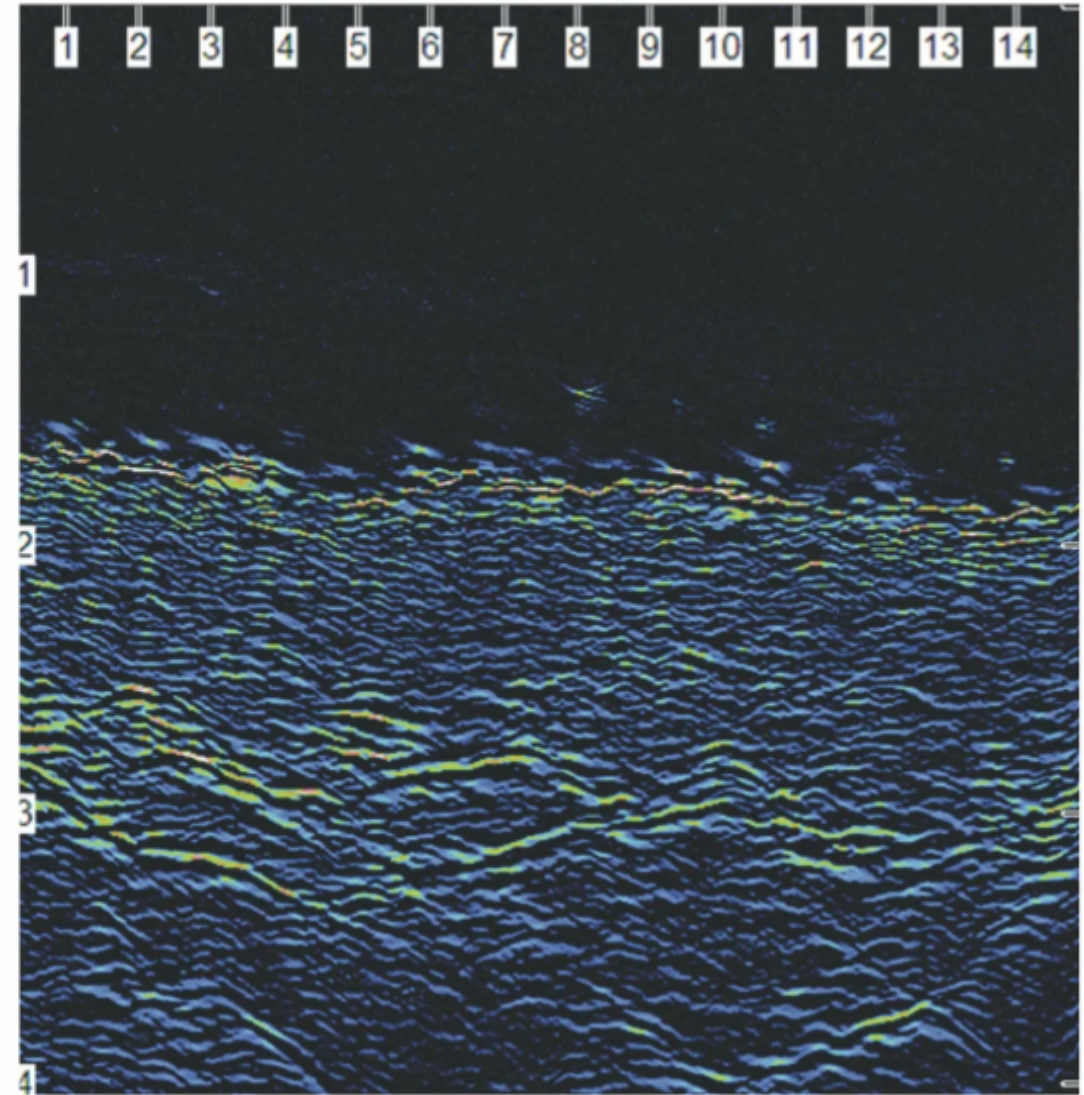

10 MINUTES POST JUVASONIC
TEAR TROUGH
62 YEAR OLD WOMAN